DOI: 10.4274/eamr.galenos.2019.18189 Eur Arch Med Res 2019; 35 (4):257-9



Kounis Syndrome as a Result of Anaphylactic Reaction to Gold Dust: A Case Report

📵 Öner Bozan, 📵 Asım Kalkan, 📵 Şeref Emre Atiş, 📵 Bora Çekmen, 📵 Adnan Türk

İstanbul Okmeydanı Training and Research Hospital, Clinic of Emergency Medicine, İstanbul, Turkey

Abstract

Kounis syndrome (KS) is described as the provocation of an acute coronary syndrome through activation of mast cells resulting in allergy, hypersensitivity, anaphylaxis, or anaphylactoid reaction. The case is here presented of a patient who developed KS with retrosternal chest pain and ST-segment elevation myocardial infarction 30 minutes after the ingestion of gold dust. A 40-year-old male without a history of allergy or atopy was admitted to the emergency room with complaints of red, itchy skin, chest pain, and shortness of breath 30 minutes after exposure to gold dust. Arterial blood pressure was 129/72 mmHg, pulse rate was 94 bpm, and oxygen saturation was 98%. On physical examination, urticarial lesions were observed on the anterior chest wall without uvula edema and pulmonary bronchospasm. Electrocardiogram (ECG) showed ST elevation in the V1-V6 and aVL leads. High sensitivity Troponin I level was measured as 12.1 ng/L (reference=0-19.8 ng/L), and the Troponin I levels increased to 229.7 ng/L two hours later. KS was considered because of the findings of chest pain, urticaria on the body, and lack of cardiac disorder. KS should be kept in mind in cases that present with allergic reactions together with chest pain following exposure to agents to which the immune system may be allergic. Cardiac enzymes can either be normal or elevated in these patients. ECG usually has ST, and the T wave changes.

Keywords: Kounis syndrome, anaphylactic reaction, gold dust

INTRODUCTION

Kounis syndrome (KS) is described as the provocation of an acute coronary syndrome (ACS) by the activation of mast cells resulting in allergy, hypersensitivity, anaphylaxis, or an anaphylactoid reaction. Drugs, food, environmental factors (insect bite, bee sting, pollens, latex contact), and intracoronary stent placement can be there as on which trigger the allergic reaction (1). In this paper, the development of KS with retrosternal chest pain and ST segment elevation myocardial infarction after 30 minutes following the ingestion of gold dust exposure is discussed.

CASE REPORT

A 40-year-old male without a history of allergy or atopy was admitted to the emergency room with complaints of red, itchy skin, chest pain, and shortness of breath 30 minutes after exposure to gold dust. Arterial blood pressure was 129/72 mmHg, pulse rate 94 was bmp, and oxygen saturation was 98%. On physical examination, urticarial lesions were found on the

patient's anterior chest wall without uvula edema and pulmonary bronchospasm (Figure 1). His electrocardiogram (ECG) showed ST elevation in V1-V6 leads (Figure 2). High sensitivity Troponin I level was measured as 12.1 ng/L (reference=0-19.8 ng/L), and the Troponin I levels increased to 229.7 ng/L two hours later. KS was considered because of the findings of chest pain, urticaria on the body, and lack of cardiac disorder. The patient was consulted with cardiology. Echocardiography showed segmental cardiac wall abnormalities with 50% ejection fraction. Coronary angiography revealed no sign of atherosclerosis. The patient was diagnosed to have a KS type 1 variant, secondary to gold dust ingestion.

DISCUSSION

Allergic events can cause not only angina episodes but also acute myocardial infarction (2,3). KS was first described in 1991 and has a clinical spectrum ranging from chest pain with an acute or chronic allergic reaction to acute myocardial infarction (1).



Address for Correspondence: Öner Bozan, İstanbul Okmeydanı Training and Research Hospital, Clinic of Emergancy Medicine, İstanbul, Turkey

Phone: +90 505 512 15 00 E-mail: onerbozan@gmail.com ORCID ID: orcid.org/0000-0002-4195-2601

Cite this article as: Bozan Ö, Kalkan A, Atiş ŞE, Çekmen B, Türk A. Kounis Syndrome as a Result of Anaphylactic Reaction to Gold Dust: A Case Report. Eur Arch Med Res 2019; 35 (4): 257-9

©Copyright 2019 by the Health Sciences University, Okmeydanı Training and Research Hospital European Archives of Medical Research published by Galenos Publishing House.

Received: 06.03.2019

Accepted: 31.05.2019

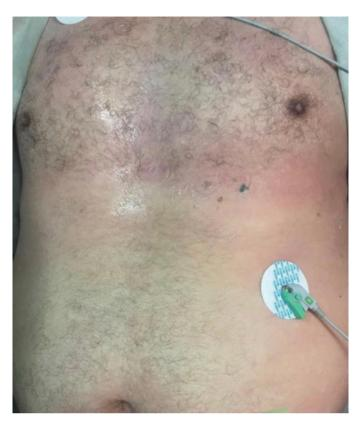

Figure 1. Patient's rush on anterior thorax and abdomen

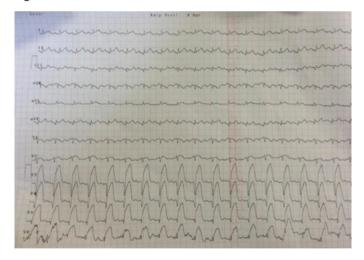

Figure 2. Patient's initial electrocardiogram when admitted to hospital Vasospasm of the coronary arteries has been suggested to be the main pathophysiologic mechanism (4). In 1998, Braunwald (5) reported that allergic reactions could induce vasospastic angina with mediators such as histamine and leukotrienes acting on coronary vascular smooth muscle. Two types of KS have been described (6). In type 1 variant, patients have normal coronary arteries. An acute allergic event induces coronary artery spasm, resulting in chest pain and ischemic electrocardiographic changes. Cardiac enzymes can either be normal or elevated, which reflects progression to an acute myocardial infarction (2).

The mechanism responsible for this type would be endothelial dysfunction or microvascular angina (7). In type 2, patients have underlying coronary artery disease, and chest pain occurs during an acute allergic reaction (8). An acute allergic episode can induce plaque erosion or rupture manifesting as an acute myocardial infarction (2,9). We know that several antibiotics have been associated with allergic reactions and KS. An ACS with ST elevation after exposure to amoxicillin was reported by Vivas et al. (3). In the present case, the allergic reactions resulting in chest pain were seen 30 minutes after exposure to gold dust. According to our knowledge, this is the first case with gold dust induced by KS.

The primary treatment of KS is the management of ACS and regression of the allergic reaction. The regression of symptoms of the allergic reaction with steroids and antihistamines may be enough to resolve coronary vasospasm (10).

CONCLUSION

KS should be kept in mind in cases that present with allergic reactions along with chest pain following exposure to agents that may be allergic to the immune system. Cardiac enzymes can either be normal or elevated in these patients. ECG would have ST and T wave changes, which would be normal.

Ethics

Informed Consent: Was obtained.

Peer-review: Externally peer-reviewed.

Authorship Contributions

Surgical and Medical Practices: Ö.B., A.K., Concept: Ş.E.A., Design: Ö.B., A.K., Data Collection or Processing: Ö.B., A.T., Analysis or Interpretation: Ş.E.A., Literature Search: B.Ç., A.T., Writing: A.K., Ş.E.A.

Conflict of Interest: No conflict of interest was declared by the authors.

Financial Disclosure: The authors declared that this study received no financial support.

REFERENCES

- 1. Kounis NG, Zavras GM. Histamine-induced coronary artery spasm: the concept of allergic angina. Br J Clin Pract 1991;45:121-8.
- 2. Lopez PR, Peiris AN. Kounis syndrome. South Med J 2010;103:1148-55.
- Vivas D, Rubira JC, Ortiz AF, Macaya C. Coronary spasm and hypersensitivity to amoxicillin: Kounis or not Kounis syndrome? Int J Cardiol 2008;128:279-81.

- 4. Gázquez V, Dalmau G, Gaig P, Gómez C, Navarro S, Mercé J. Kounis syndrome: report of 5 cases. J Investig Allergol Clin Immunol 2010;20:162-5.
- Braunwald E. Unstable angina: an etiologic approach to management. Circulation 1998;98:2219-22.
- Biteker M. A new classification of Kounis syndrome. Int J Cardiol 2010;145:553.
- 7. Tavil Y, Turfan M, Türkoğlu S, Abaci A. Kounis syndrome secondary to amoxicillin/clavulanic acid use. Int J Cardiol 2008;124:e4-e7.
- 8. Kounis GN, Soufras GD, Kouni SA, Kounis NG. Hypersensitivity myocarditis and hypersensitivity coronary syndrome (Kounis syndrome). Am J Emerg Med 2009;27:506-8.
- 9. Kounis NG. Kounis syndrome (allergic angina and allergic myocardial infarction): a natural paradigm? Int J Cardiol 2006;110:7-14.
- 10. Tok D, Ozcan F, Sentürk B, Gölbaşı Z. Parenteral penisilin kullanımını takiben gelişen akut koroner sendrom olgusu: Kounis sendromu. Arch Turk Soc Cardiol 2012;40:615-9.